Schultergelenk

Humeroscapulargelenk

Ansicht von ventral



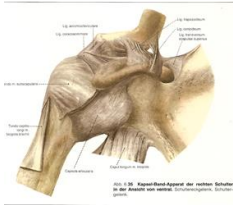

Schnitt in der Frontalebene



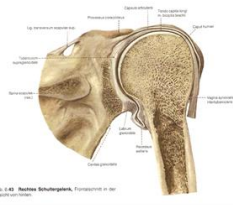

Rotatorenmanschette (cingulohumerale Muskulatur.)



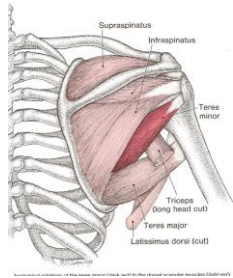

Übersicht dorsale Muskeln

- M. Supraspinatur
- M. Infraspinatur
- M. Teres minor
- M. subscapularis (fehlt, da ventral)

M. Spupraspinatus:
(Rotatorenmanschette,
Aussenrotator)

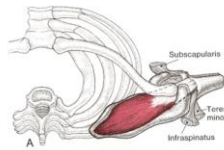

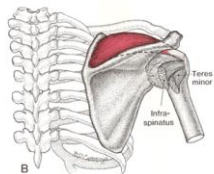

Schultergelenk

M. Infraspinatus:
(Rotatorenmanschette,
Aussenrotator)



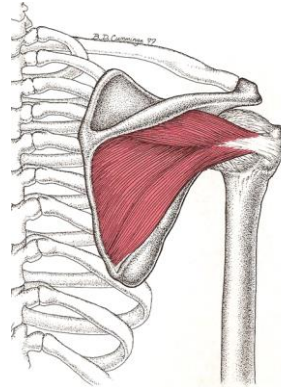

M. Teres minor:
(Rotatorenmanschette,
Aussenrotator)



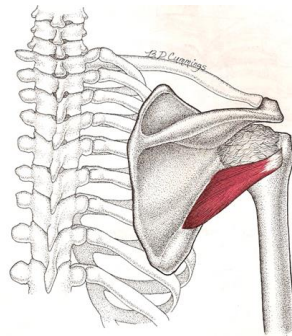

M. Subscapularis:
(Rotatorenmanschette,
Innenrotator)



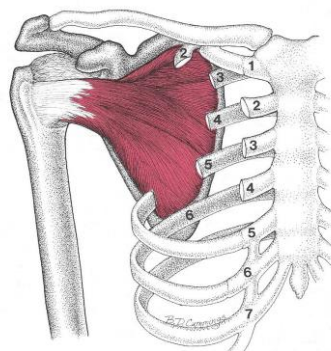

Schultergelenk

M. Teres major (cingulohumerale Muskulatur)

- ▶ Innenrotation/Extension/Adduktion



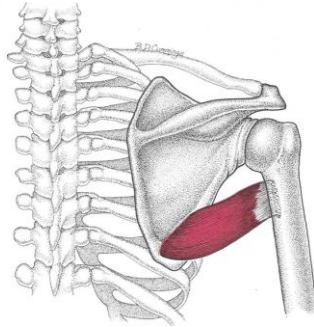

M. Deltoideus (cingulohumerale M.)

- 3 Anteile:
- Pars clavicularis (Pars anterior)
- Pars akromialis (Pars medialis)
- Pars spinalis (Pars dorsalis)

- ▶ Abduktion aus Nullstellung
- ▶ Transversale Abd-/Add aus 90° Abduktion



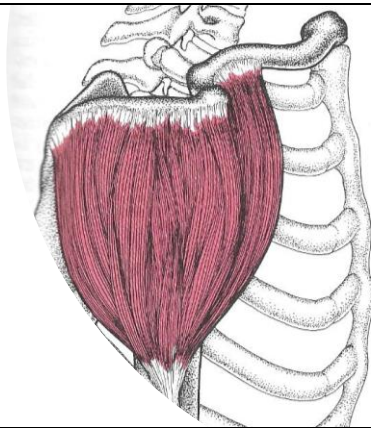

M. Coracobrachialis (cingulohumerale Muskulatur)

- ▶ Flexion



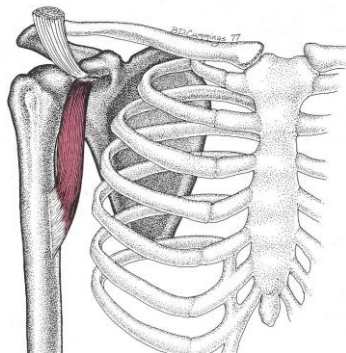

Schultergelenk

M. Pectoralis major
(cingulohumeral/
truncohumerales Muskulatur)

► Flexion, Innenrotation,
Adduktion



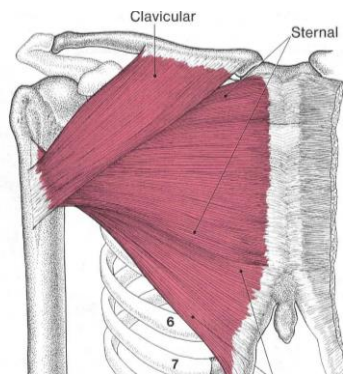

M. Latissimus
(truncohumerales
Muskulatur)

► Extension/Adduktion/
Innenrotation



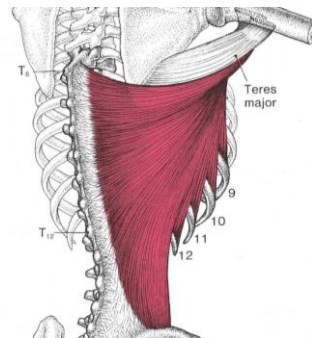

M. Bizeps

und

M. Trizeps

