Anatomie Basic
4.3 Hüft- und Oberschenkelmuskulatur



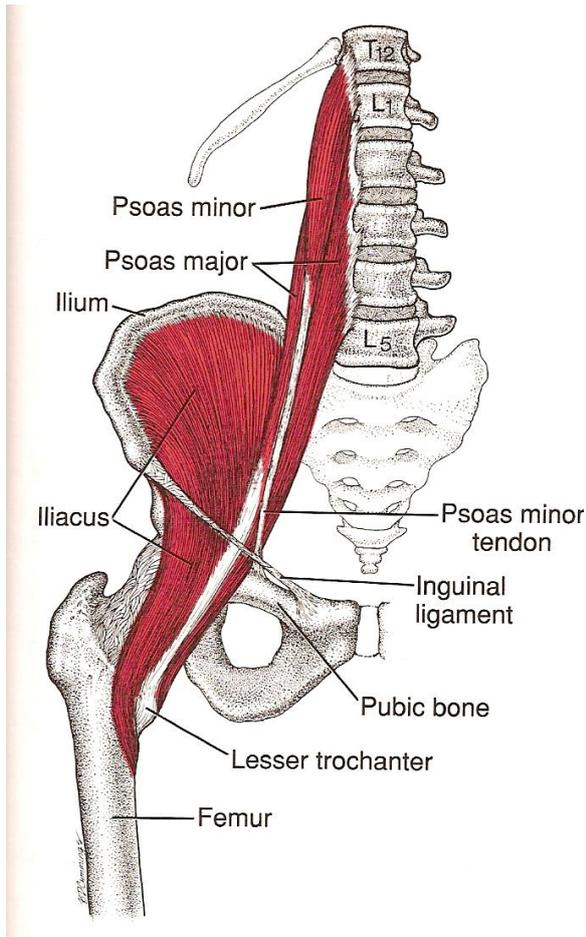

M. Iliopsoas



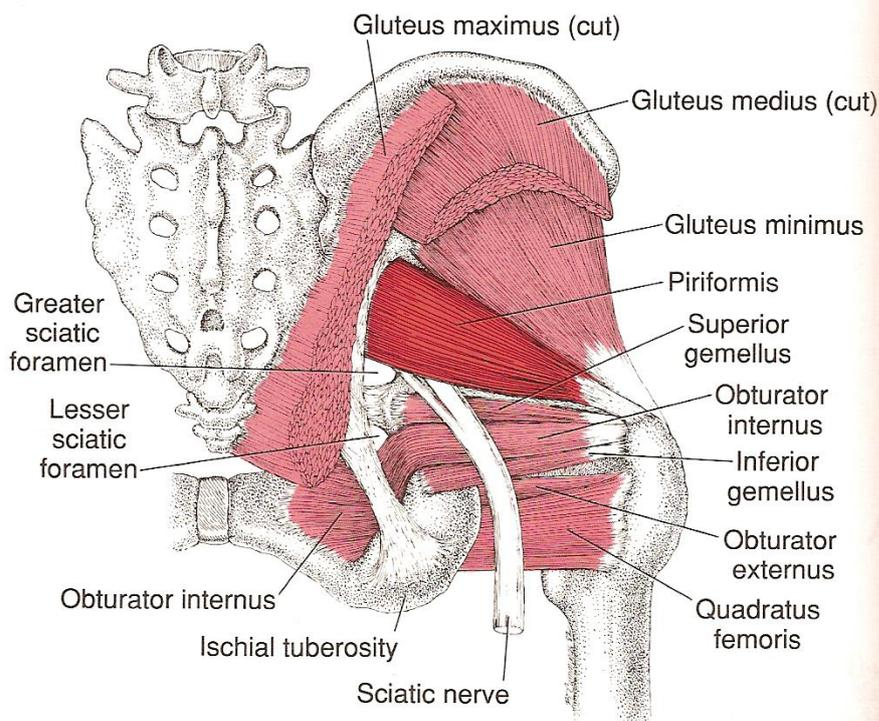

Tiefe Hüftmuskulatur,
Sicht von dorsal,
Gluteus maximus und
minimus weggetrennt

Anatomie Basic

4.3 Hüft- und Oberschenkelmuskulatur

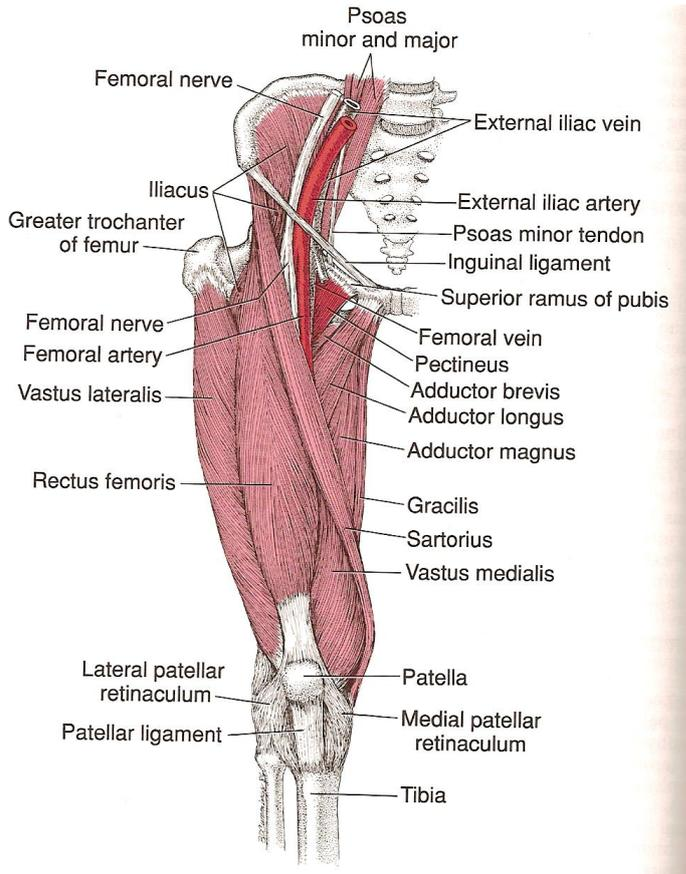

Oberschenkelmuskulatur (ventral)



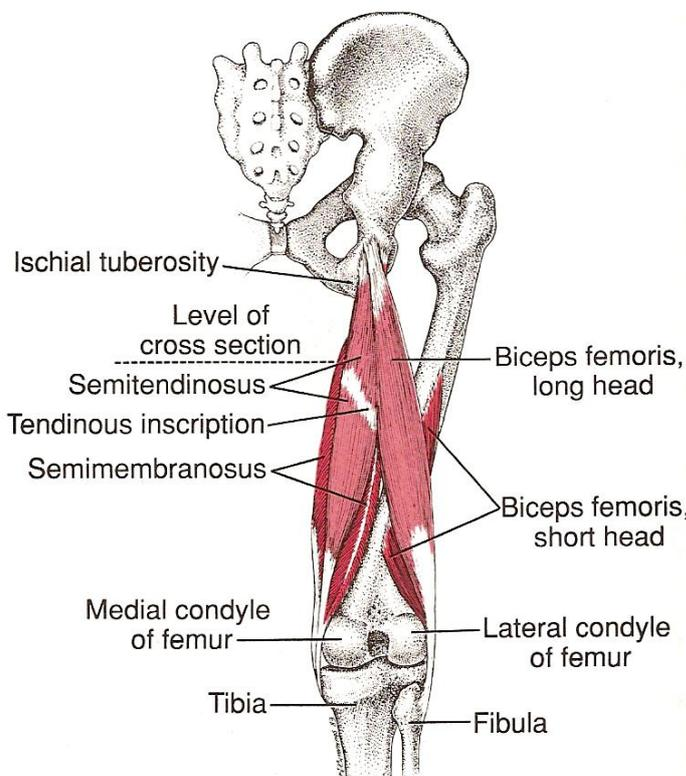

Oberschenkelmuskulatur (dorsal)

Anatomie Basic
4.3 Hüft- und Oberschenkelmuskulatur



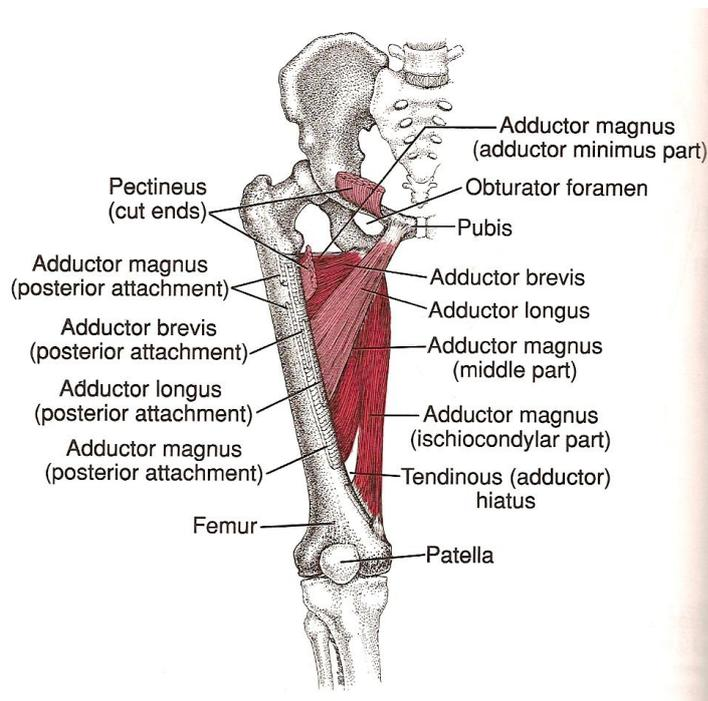

M. Adductores