3.1.2 Schultergürtelmuskulatur (Truncocinguläre Muskulatur)

M. Trapezius (Pars ascendens, Pars Transversus, Pars descendens)



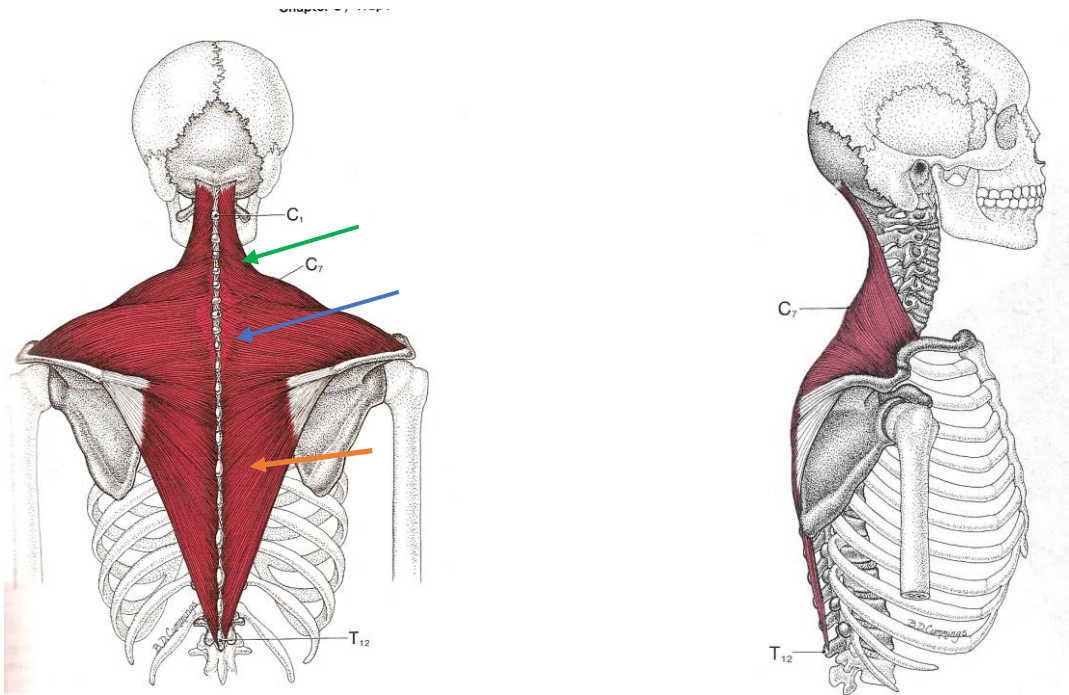

Der M. Trapezius ist unterteilt in drei Anteile:
Pars ascendens (orange), Pars transversus (blau) und Pars descendens (grün)

M. Levator scapulae



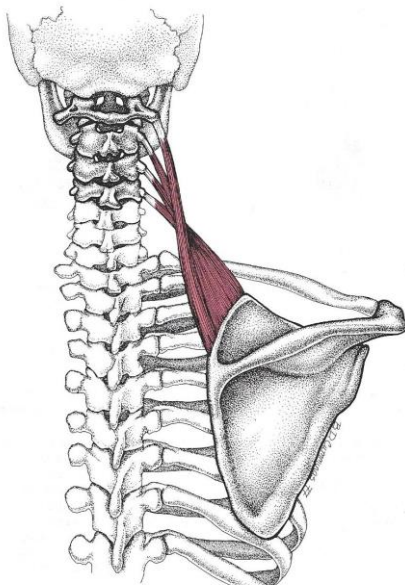

„la poubelle du corps“

Figure 10.3 Attachments of the levator scapulae muscle

M. Rhomboideen



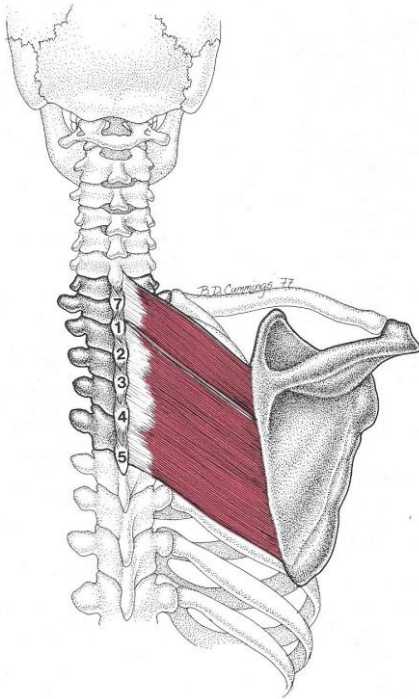

M. Serratus anterior



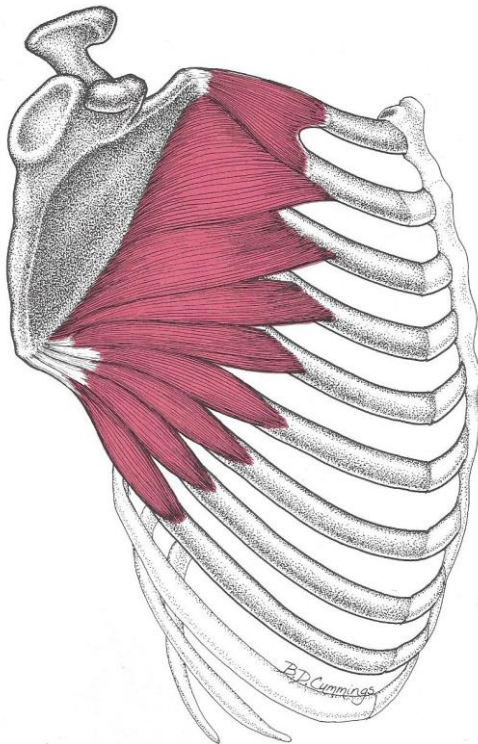

M. Pectoralis minor

